

1. Flap raised to show bone loss.



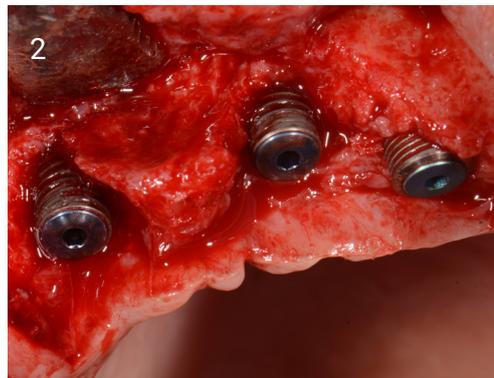

2. Implants placed in optimal position.



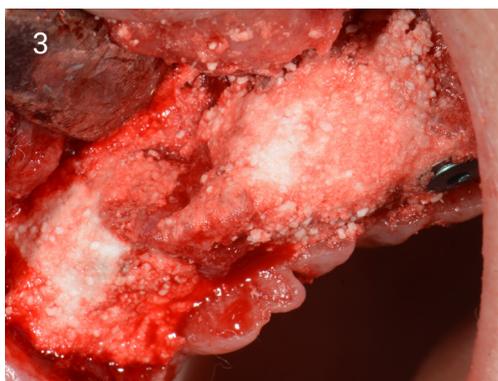

3. Grafted with EthOss®.



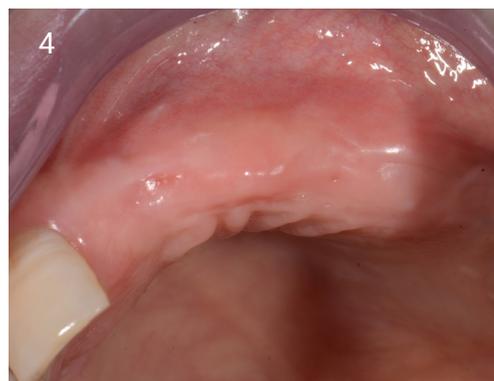

4. Ridge after 12 weeks healing.



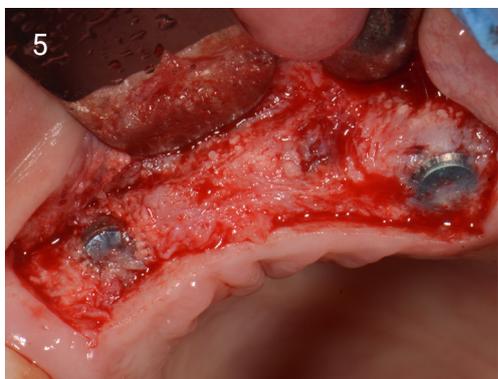

5. Flap raised to show new hard tissue covering Implant heads.



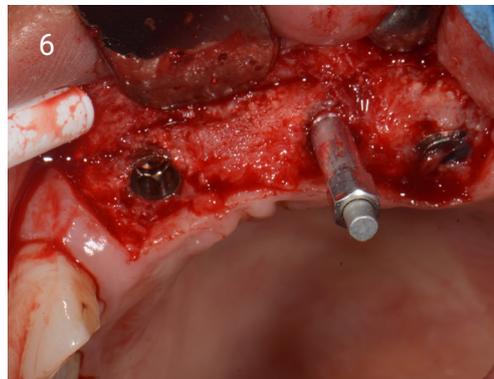

6. Osstell readings taken (each implant achieved mid-70's reading)



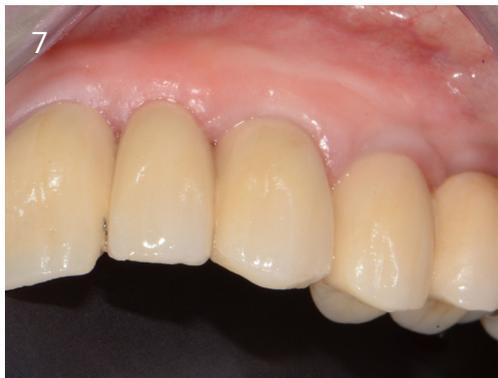

7. 1 year loaded showing long term tissue stability.



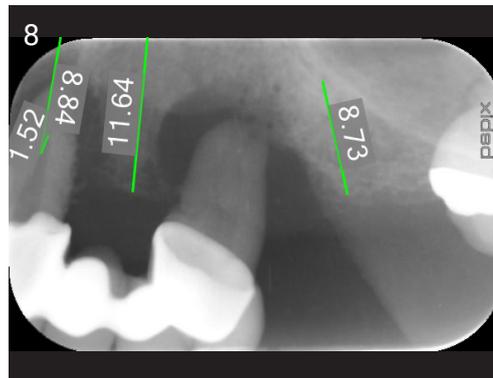

8. Periodontal disease of bridge.



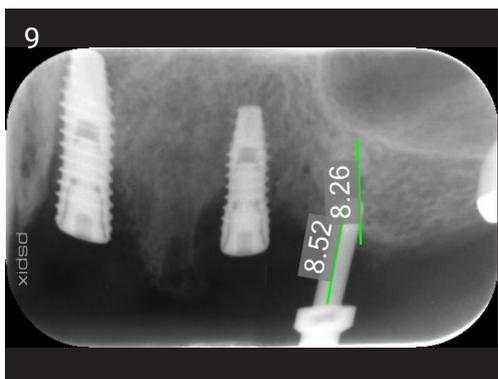

9. Placing implants showing bone defects.



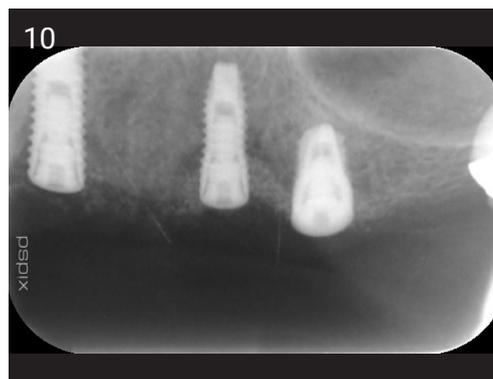

10. Grafted after 3 weeks.



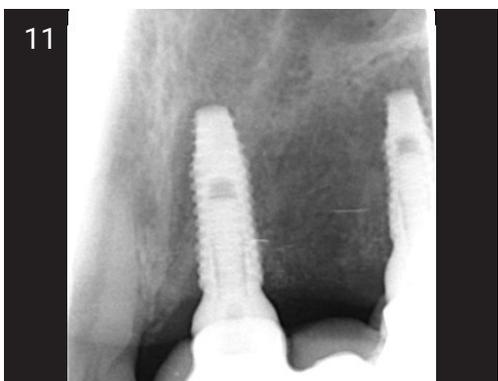

11. 1 year loaded showing stable hard tissue.